Clinics in Surgery

9

Emphysematous Pyelonephritis with Gas Containing Stag Horn Matrix Renal Stone

Solomom Nazareth, Hariharasudhan Sekar and Sriram Krishnamoorthy*

Department of Urology and Renal transplantation, Sri Ramachandra Institute of Higher Education & Research (SRIHER), India

Clinical Image

Emphysematous Pyelonephritis (EPN) is a lethal acute necrotizing infection that affects the kidney. Renal stone and obstruction further increase morbidity in patients with EPN. Simpson et al reported the first case of a gas containing stone in a 68-year-old non-diabetic man with a history of ipsilateral untreated ureteropelvic junction obstruction [1]. Paterson describes that *E. coli* infection in diabetics with an elevated blood and tissue glucose levels may contribute to a favorable environment for gas forming bacteria [2]. Peter et al. [3] reported the intracalculus metabolism by bacteria as the main mechanism producing gas inside the stone. Mortality is higher in patients with delayed presentation. Figure 1(a-d) illustrates axial and coronal sections of Computed Tomography (CT) abdomen showing left renal staghorn calculus filling up the pelvicalyceal system. The calculus demonstrates multiple air pockets within its core. The left kidney appears bulky with mild perinephric fat straining. CT scan is the gold standard for diagnosing renal calculi and can help to detect distal obstruction.

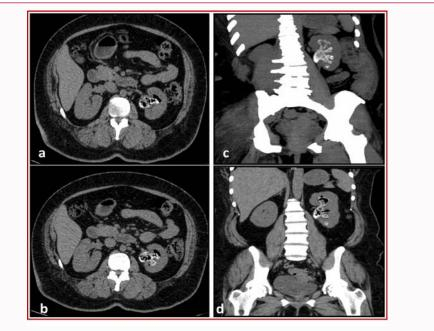

Figure 1: a, b: CT scan of abdomen, axial sections showing the stag horn calculus containing gas within it. c, d: CT scan of abdomen, coronal sections showing the stag horn calculus containing gas within it.

References

- 1. Simpson AD, Rytina ER, Ball RY, Gaches CG. "Stones, gas and gaiters": Gas-filled matrix calculi of the renal pelvis. Br J Urol. 1998;81(5):770-2.
- 2. Paterson RF, Welsch JM, Koerner T, Lingeman JE. Urinary calculus containing gas. Urology. 2002;60(1):164.
- 3. Peter J, Bhat S, Paul F. Gas-containing renal stones. Indian J Urol. 2020;36(1):67-8.

OPEN ACCESS

*Correspondence:

Sriram Krishnamoorthy, Department of Urology & Renal Transplantation, Sri Ramachandra Institute of Higher Education & Research, Chennai – 600116, India, Tel: +91 8056139257; E-mail: sriramuro@gmail.com Received Date: 22 Mar 2021 Accepted Date: 07 Jul 2021 Published Date: 09 Jul 2021

Citation:

Nazareth S, Sekar H, Krishnamoorthy S. Emphysematous Pyelonephritis with Gas Containing Stag Horn Matrix Renal Stone. Clin Surg. 2021; 6: 3242.

Copyright © 2021 Sriram Krishnamoorthy. This is an open access article distributed under the Creative Commons Attribution License, which permits unrestricted use, distribution, and reproduction in any medium, provided the original work is properly cited.